Male Anatomy

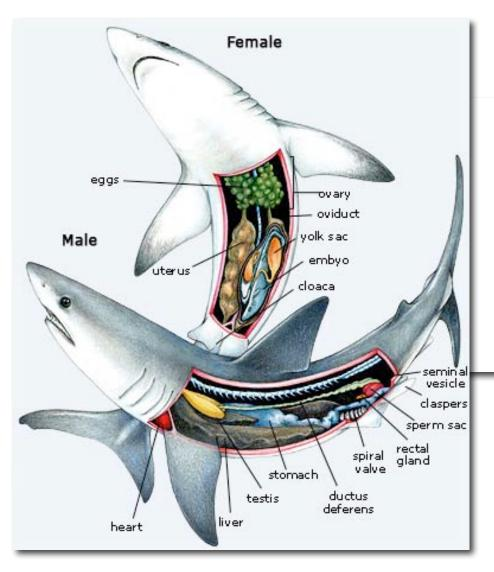

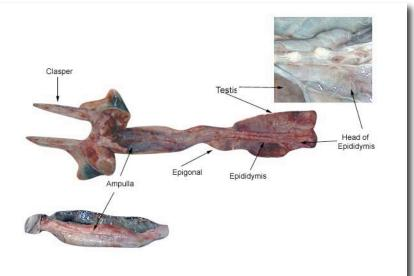

Male Anatomy

- · Primary Organ
 - testes, genetically determined in mammals
 - testis releases hormones that then control the development of secondary sex characteristics
- Secondary Organs
 - internal duct system
 - · e.g., vas deferens, epididymus
 - external genitalia
- Secondary Sexual Characters
 - e.g., antlers, coloration, facial hair

Eutherian Mammal Testes

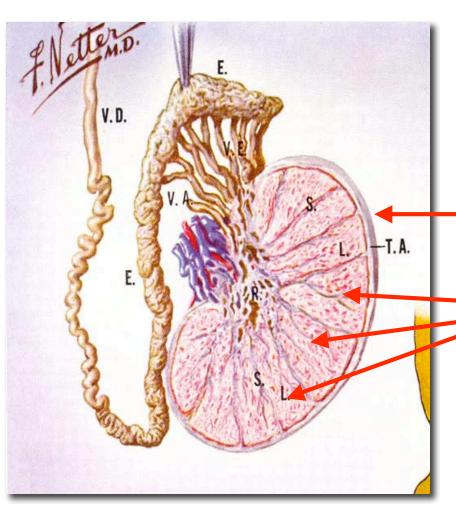

- Paired and oval shaped
- Shiny connective
 covering called the
 Tunica Albuginea
 - Divided into <u>testicular lobules</u>
 - Approximately 250 in human testis

Seminiferous tubules (ST)

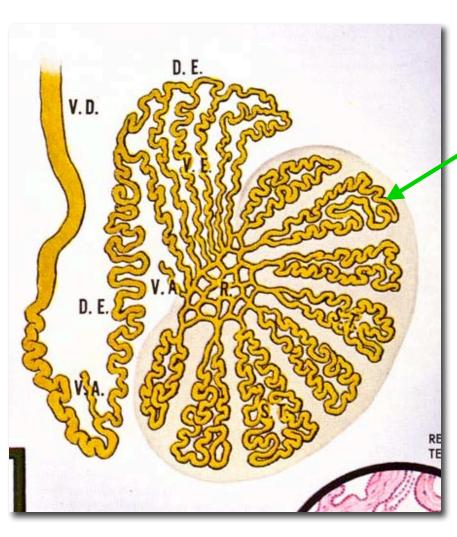

- Each testicular lobule contains several coiled seminiferous tubules (ST)
 - ST site of sperm production
- Each ST ~ 1.3 ft in humans
- Total length of ST almost the length of a football field

Testicular Histology

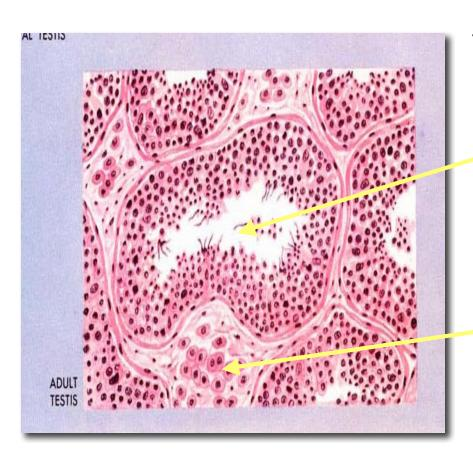

Testis is made up of 2 major compartments

1) Region inside seminiferous tubules

Spermatozoa development

- 2) Interstitial space outside ST
 - Leydig cells,
 - Androgen Production

Seminiferous Tubules

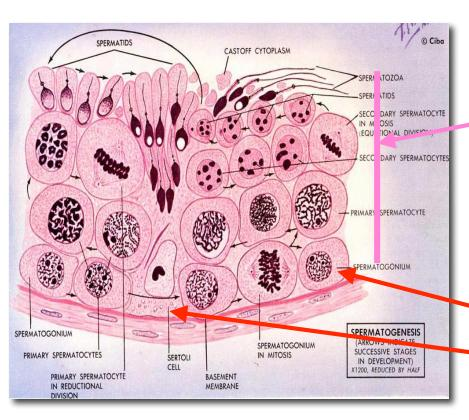

- Seminiferous tubules are lined by a <u>germinal</u> <u>epithelium</u>
- Primary product is spermatozoa
- Two cell types are found within ST
 - Germ cells
 - Sertoli cells

Interstitial space

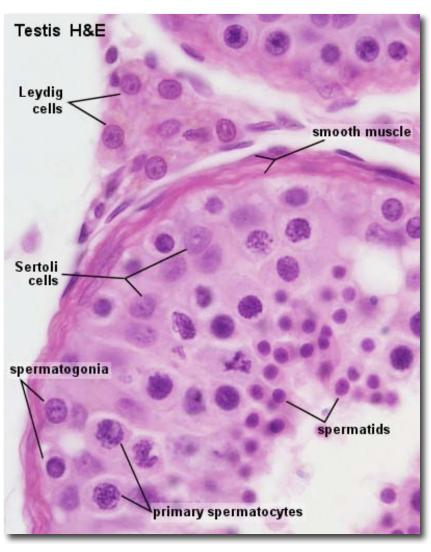

- Outside the ST
- Leydig cells
 - Responsible for androgen production in response to LH

Blood testis barrier

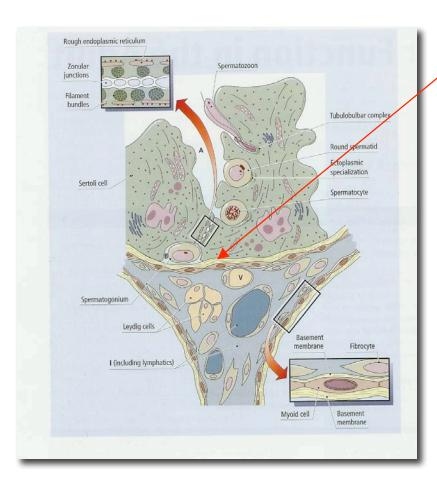

Limits fluid transfer between adluminal and basal and interstitial compartments

Prevents gametes entering interstitial space

Blood testis barrier 2

- The two compartments are separated by a blood testis barrier
 - Consists of a series of gap and tight junctions that serve as a physiological barrier separating the sertoli cells from the capillaries located in the interstitial space.
 - Function: prevents immune response to "foreign" protein of gametes
 - Sperm granuloma

Ducts in males

- All ducts in human <u>males</u> are derived from the primitive kidney
 - termed the Wolffian ducts
 - · (or archinephric duct)

Ducts in males

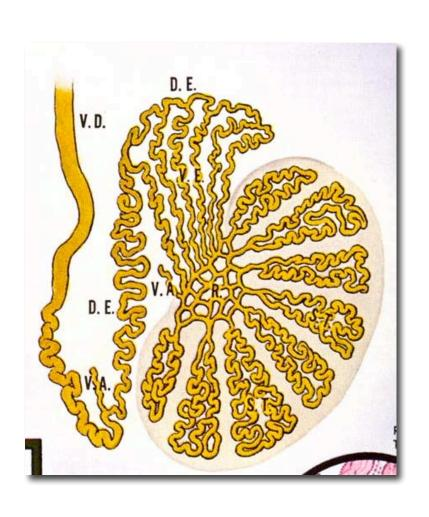

- 1) Seminiferous tubules -
- 2)Tubuli recti (straight tubules)
- 3) Rete testis- branched network of ducts
- 4) <u>Vasa efferentia</u>- carry to single common duct
- 5) Epididymis single duct (>15 ft in human male)
- 6) <u>Vas deferens</u> pass out scrotum through inguinal canal to the urethra.

Epididymis

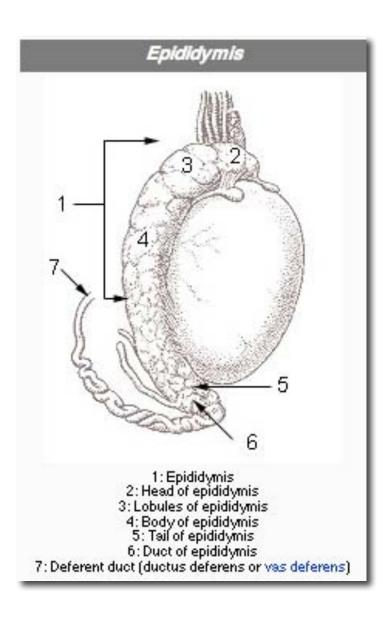

- Store sperm
- Maturation of sperm

Accessory Glands

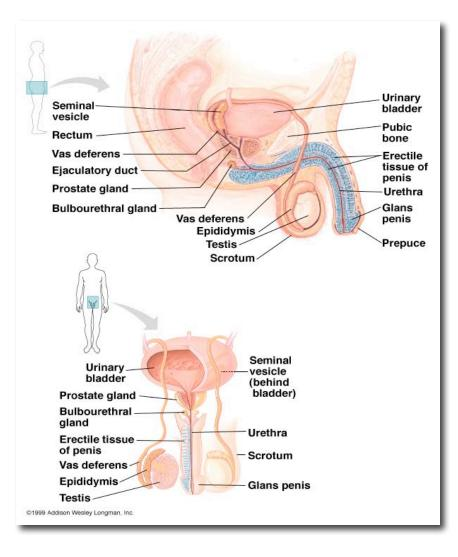

- Seminal Vessicles
- Prostate gland
- Bulbourethral glands
- Involved in the production of semen

Seminal Vesicles

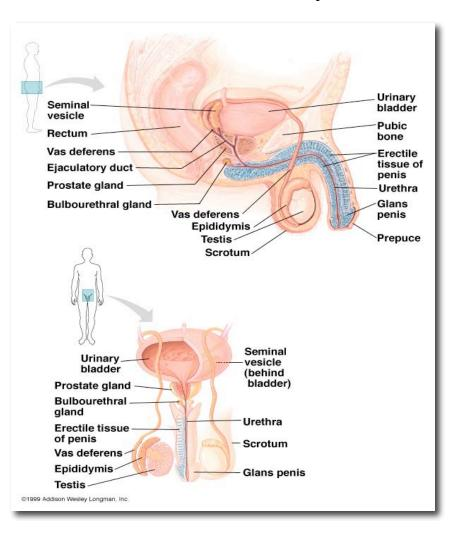

- Secrete alkaline, viscous fluid
- High fructose content
- Comprises the majority of semen

Prostate Gland

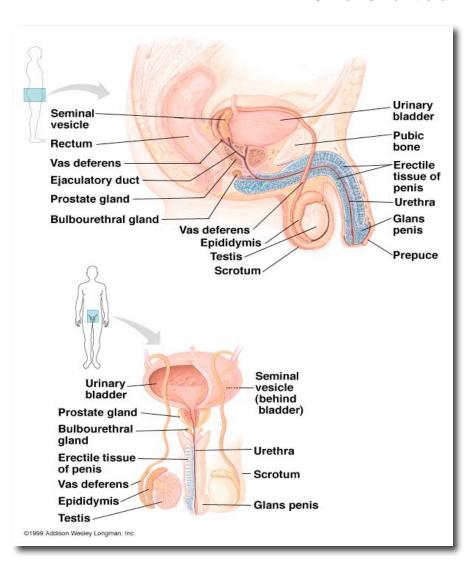

- Adds an alkaline solution to semen
- Facilitates a favorable environment for sperm in the more acidic vagina and female reproductive tract
- 13-33% of semen

Bulbourethral Glands

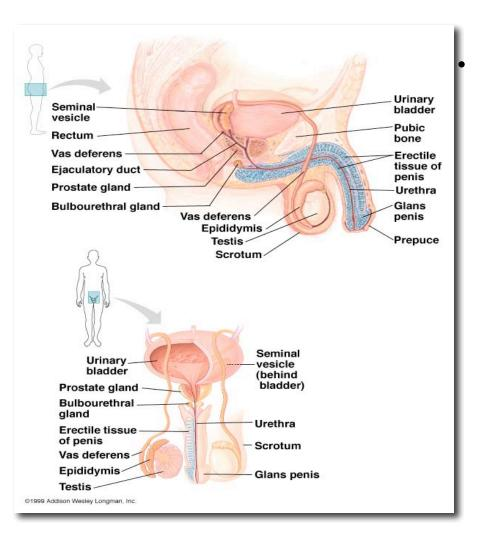

Secrete lubricant

Function of Ducts and Accessory Glands

- Sperm transport
- Sperm Storage
- Sperm maturation
- Production of semen

Comparative testis anatomy

- · Paired (embryologically) in all species
 - Can be fused

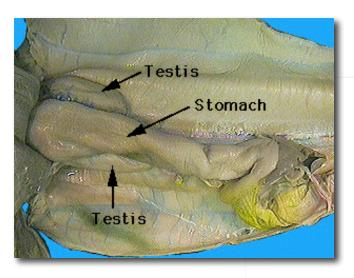

Shark

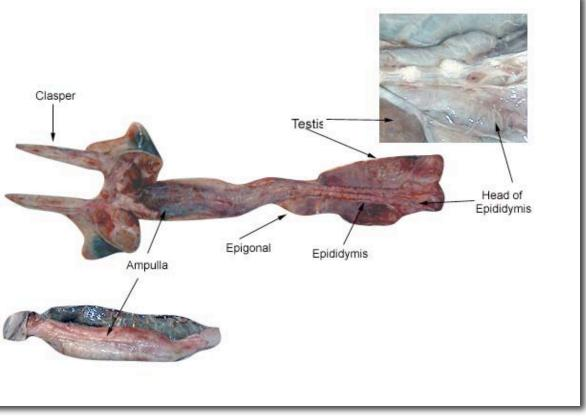

Comparative testis anatomy

- · Paired (embryologically) in all species
 - Can be fused

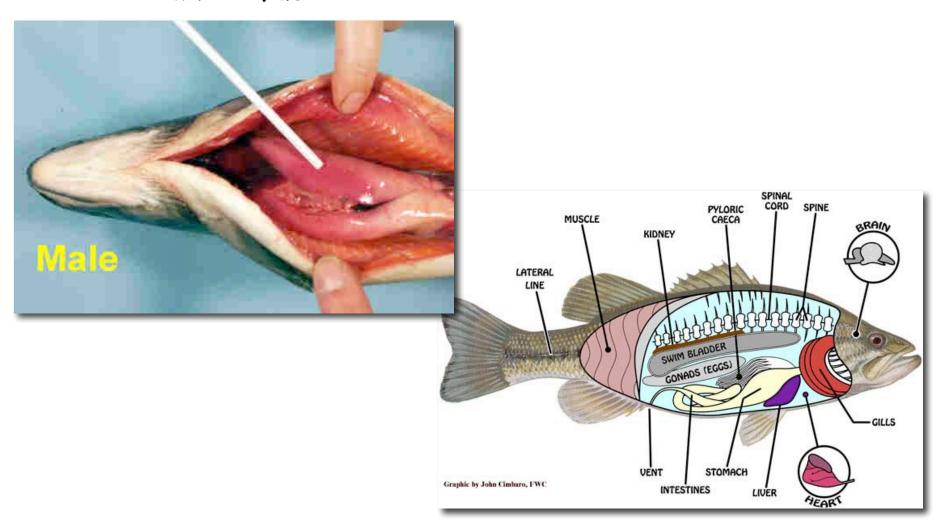

Birds - Ducts

- sperm leave testes and enter epididymis
 - very small in the bird
 - not divided into three parts like mammals
- then enter the ductus deferens
 - long narrow tube travels next to the ureter
 - ends at cloaca
- psittacines (parrots)
 - sperm storage in the ductus deferens
- passerines (finches, canaries, etc.)
 - sperm stored in the "seminal glomus"
 - convoluted structure at the end of the ductus

